

ORIGINAL RESEARCH

Evaluation of the Patterns of Benign Bone Tumors and Tumor-like Lesions: A Retrospective Survey

Tuna Demirbas, MD*



Department of Radiology, Bagcilar Training and Research Hospital, Turkey

*Corresponding author: Tuna Demirbas, MD, Department of Radiology, Bagcilar Training and Research Hospital, Dr. Sadik Ahmet Street, Bagcilar, Istanbul, Turkey, Tel: +9053-2516-6916, Fax: +9021-2440-4242

Abstract

Background: The aim of this study was to retrospectively evaluate epidemiology, distribution and radiological features of newly diagnosed benign bone tumors and tumor like lesions in our radiology department.

Methods: Computed tomography (CT) and/or magnetic resonance imaging (MRI) examinations performed between January 2018 and December 2019 in musculoskeletal radiology section were retrospectively re-evaluated by an experienced radiologist according to age, gender, radiological classification and location.

Results: There were 247 patients (106 females, 141 males) aged between 8 and 64 years (mean age 30.65 ± 15.7 years) with benign bone lesions diagnosed for the first time. Most common diagnosis was osteochondroma seen in 37% of the patients (n: 91). Mean age was 30.18 ± 17.7 . There were a male dominance with 57 males (62.6%) and 34 females (37.4%). Respective mean ages for both sexes were 23.92 ± 12 and 39.22 ± 21.2 . Lesions were most commonly located around knee joint. 35% of patients (n: 86; 47 female, 39 male) were diagnosed as enchondroma. Mean age was 34.9 ± 13.4 . Most common location was femur.

Fibrous cortical defects and non-ossifying fibromas, collectively known as fibroxanthoma or metaphyseal fibrous defect, were the third common seen benign bone lesion with a percentage of 18 (n: 45). There were no sex predilection with 21 females and 24 males. Mean age was 25.66 ± 13.7 , 51% of cases were seen in femur. Osteoid osteomas were comprised 10% of the cases (n: 25). There was a male predilection (21 males and 4 females) and long tubular bones were most common locations. Other rare lesions were not included into the study for statistical purposes.

Conclusion: Knowledge of the properties of benign bone tumors is important. Because they are rarely seen, the diagnosis may be delayed. Benign bone tumours are most

frequent in children and young adults, although they may also present in later stages of life. The incidence of benign bone tumours varies depending on the type. The most common type is osteochondroma. Although plain radiography is essential for diagnosis, CT and MRI examinations provide additional information. Treatment is indicated for symptomatic patients and for the patients with a risk of pathological fracture or deformity. In conclusion our findings were overall consistent with the literature.

Demirbas. Int J Radiol Imaging Technol 2021, 7:083

DOI: 10.23937/2572-3235.1510083

Volume 7 | Issue 2

Open Access

Keywords

Benign, Bone, Tumor, Radiology, Epidemiology

Abbreviations

CT: Computed Tomography; MRI: Magnetic Resonance Imaging

Introduction

Primary bone tumors are rare, accounting for 0.2-0.5% of all malignancies, and most are benign in nature [1]. The actual incidence of benign bone tumors is controversial because most of the patients are asymptomatic and their presentations are unspecific thus these tumors remain largely undiagnosed [2-7].

The diagnoses of benign bone tumors are made mostly when radiological examinations are done for other conditions. Since many bone tumors have a predilection for age, sex and anatomic locations these information's may establish a first step in the diagnosis [8,9]. Data about epidemiology of musculoskeletal tumors is not profound and according to some researches distribution of primary bone tumors has variation in different regions around the globe [10-13]. Therefore, knowledge of the epidemiology in each



Citation: Demirbas T (2021) Evaluation of the Patterns of Benign Bone Tumors and Tumor-like Lesions: A Retrospective Survey. Int J Radiol Imaging Technol 7:083. doi.org/10.23937/2572-3235.1510083 **Accepted:** December 06, 2021; **Published:** December 08, 2021

Copyright: © 2021 Demirbas T. This is an open-access article distributed under the terms of the Creative Commons Attribution License, which permits unrestricted use, distribution, and reproduction in any medium, provided the original author and source are credited

Table 1: Distribution of benign bone tumors diagnosed in our radiology department between January 2018 and December 2019.

Lesion	Number of cases	Male:Female	Percentage (%)	Mean age ± SD (years)
Osteochondroma	91	57:34	37	30.18 ± 17.7
Enchondroma	86	39:47	35	34.90 ± 13.4
Fibroxanthoma	45	24:21	18	25.66 ± 13.7
Osteoid osteomas	25	21:4	10	19.33 ± 4.04

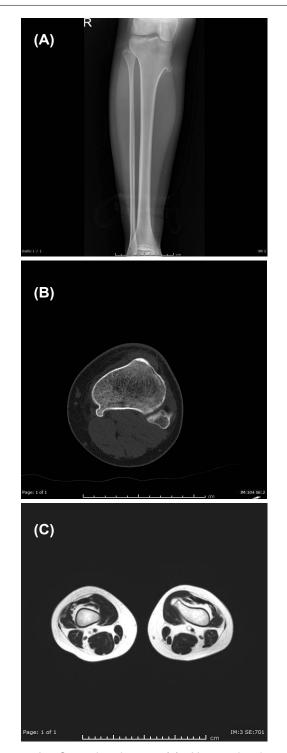

Figure 1: Osteochondroma: (a) X-ray showing an osteochondroma arising from proximal metaphyseal region of right tibia in a 14-years-old female, (b) Axial CT image of left tibia of a 20-years-old male. Apedunculated osteochondroma can be seen on posteromedial aspect of tibia, (c) Axial T2W MRI image demonstrating an osteochondrome projecting from left femur of a 20-years-old male. Note the high signal of the cartilage cap.

region can be useful for early diagnose. In the diagnosis of benign bone tumors radiological examination is the most important step providing information in extent and nature of bone tumors and also in differential diagnosis. In addition to radiography, CT and MRI are very helpful in the diagnosis of solitary bone lesions [14]. The aim of this study was to retrospectively evaluate epidemiology, distribution and radiological features of newly diagnosed benign bone tumors in our radiology department.

Methods

This study was designed as a retrospective study. Computed tomography (CT) and/or magnetic resonance imaging (MRI) examinations performed between January 2018 and December 2019 in musculoskeletal radiology section of the radiology department were reevaluated by an experienced radiologist. Benign bone lesions of the axial skeleton are not included into the study. Obtained data was analyzed according to age, gender, anatomic location and radiological diagnosis.

Results

There were 247 patients (106 females, 141 males) aged between 8 and 64 years (mean age 30.65 ± 15.7 years) with benign bone tumors and tumor-like lesions diagnosed for the first time. Patients were grouped according to radiological diagnosis, age, gender, and anatomic location (Table 1).

Most common diagnosis was osteochondroma seen in 37% of the patients (n: 91). Mean age was $30.18 \pm$ 17.7. There were a male dominance with 57 males (62.6%) and 34 females (37.4%). Respective mean ages for both sexes were 23.92 ± 12 and 39.22 ± 21.2 . Lesions were most commonly located around knee joint especially at tibia (Figure 1). Other lesions were seen at humerus, scapula, phalanges of hand and iliac bone in decending order. In 8 patients lesions were multiple indicating osteochondromatosis. Cartilage cap thickness was measured in MRI examinations and being under 1.5 cm there was no malignant degeneration suspicion in the study population.

86 patients, 35% of study population, were diagnosed as enchondroma. 47 patients were female where as 39 patients were male. Mean age was 34.9 ± 13.4 . Most common location was femur (Figure 2), followed by tubular bones of hand (Figure 3a). Rare locations such as iliac bone were also encountered (Figure 3b).

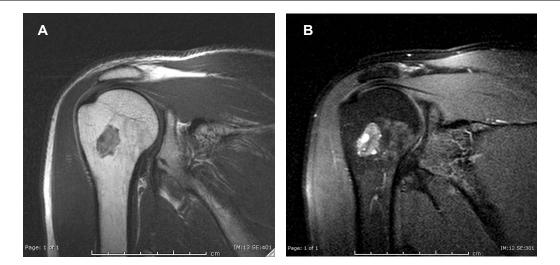

Figure 2: Enchondroma in 40-years-old male: (a) T1W and (b) T2W coronal MRI images of right humerus showing intramedullary located lesion at proximal metaphyseal region.

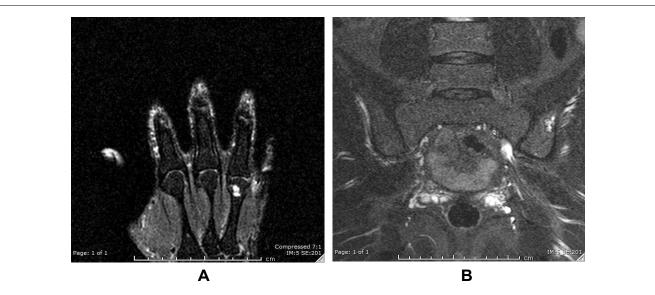

Figure 3: Enchondroma: (a) located at 4th metacarpal bone in a 68-years-old male which is a common location for enchondroma; (b) located at left iliac bone in 34-years-old male which is a rare location for enchondroma. On both T2W coronal MRI images typical background high signal is noted.

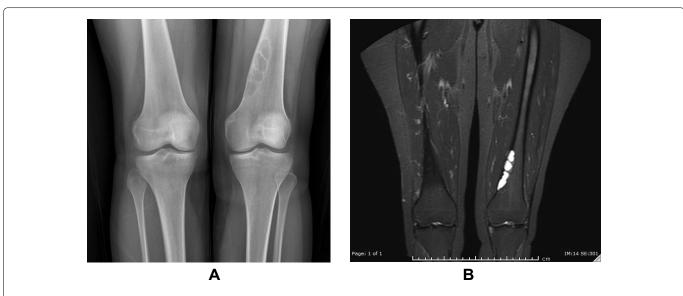

Figure 4: Metaphyseal fibrous defect in left femur of a 20-years-old female: (a)X-ray and (b) coronal T2W MRI image showing non-neoplastic fibrous bone lesion in distal metaphysis-diaphysis.

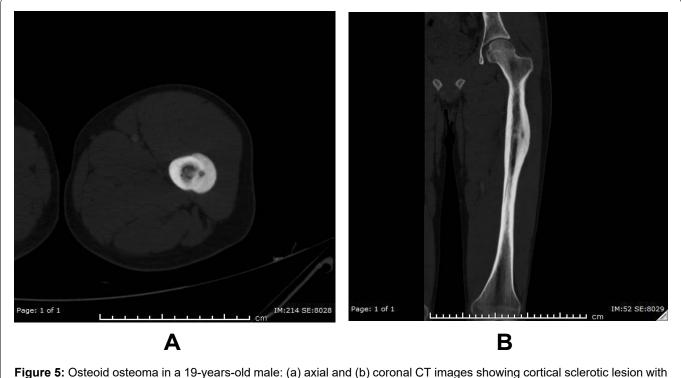

lucent nidus located at left femur.

Fibrous cortical defects and non-ossifying fibromas, collectively known as fibroxanthoma or metaphyseal fibrous defect, were the third common seen benign bone lesion in the study population with a percentage of 18 (n: 45). There were no sex predilection with 21 females and 24 males. Mean age was 25.66 ± 13.7. %51 of cases were seen in femur (Figure 4).

Osteoid osteomas were comprised 10% of the cases (n: 25). There was a male predilection (21 males and 4 females) and long tubular bones were most common locations (Figure 5).

Lesions like aneurysmal bone cyst and fibrous dysplasia were rarely encountered and were not included into the study for statistical purposes.

Discussions

Knowledge of the properties of benign bone lesions is important. Because they are rarely seen, the diagnosis may be delayed. The incidence of benign bone tumors and tumor-like lesions varies depending on the type.

Benign bone tumours and tumor-like lesions are most frequently seen in children and young adults, although they may also present in later stages of life [7]. The mean ages of the patients in this study also had shown that benign bone tumors are more frequent in the younger population.

Common benign bone tumors include osteochondroma, endochondroma and osteoid osteoma where as common tumor-like lesions include non-ossified fibroma, simple bone cyst, and fibrous dysplasia [15]. The most common benign bone tumor is osteochondroma [16]. In this study, the most frequent lesion was found as osteochondroma consisted with literature.

Although plain radiography is essential for diagnosis, CT and MRI examinations provide additional information [17]. Epidemiologic studies also have contribution in differential diagnosis and management of benign bone lesions. Treatment is indicated for symptomatic patients and for the patients with a risk of pathological fracture or deformity [18].

In conclusion our findings were overall consistent with the literature.

References

- 1. Fletcher CD, Unni KK, Mertens F (2002) Pathology and genetics of tumours of soft tissue and bone. World Health Organization classification of tumours. IARC Press, Lyon, France.
- Eyre R, Feltbower RG, Mubwandarikwa E, Eden TO, McNally RJ (2009) Epidemiology of bone tumours in children and young adults. Pediatr Blood Cancer 53: 941-952.
- Eyesan SU, Idowu OK, Obalum DC, Nnodu OE, Abdulkareem FB (2011) Surgical consideration for benign bone tumors. Niger J Clin Pract 14: 146-150.
- 4. Bahebeck J, Atagana R, Eyenga V, Pisoh A, Sando Z, et al. (2004) Bone tumors in Cameroon: Incidence, demography and histopathology. Int Orthop 7: 315-317.
- Baena-Ocampo Ldel C, Ramirez-Perez E, Linares-Gonzalez LM, Delgado-Chavez R (2009) Epidemiology of bone tumors in Mexico City: Retrospective clinicopathologic study of 566 patients at a referral institution. Ann Diagn Pathol 13: 16-21.
- Blackwell JB, Curnow MN (2007) Benign bone tumors in Western Australia, 1972-1996. Pathology 39: 567-574.
- 7. Vlychou M, Athanasou NA (2008) Radiological and

pathological diagnosis of pediatric bone tumors and tumorlike lesions. Pathology 40: 196-216.

- Forest M, Coindre JM, Diebold J (1997) Pathology of tumors. In: Forest M, Tomeno B, Vanel D, Orthopedic surgical pathology: Diagnosis of tumors and pseudotumoral lesions of bone and joints. Churchill Livingstone, Edinburgh, 71-516.
- Resnick D, Kyriakos M, Greenway GD (1995) Tumors and tumor-like lesions of bone: Radiographic principles. In: Resnick D, Diagnosis of bone and joint disorders. Saunders, Philadelphia, 3613-3627.
- Resnick D, Kyriakos M, Greenway GD (1995) Tumors and tumor-like lesions of bone: Imaging and pathology of specific lesions. In: Resnick D, Diagnosis of bone and joint disorders. Saunders, Philadelphia, 3628-3938.
- Magid D (1993) Two-dimensional and three-dimensional computed tomographic imaging in musculoskeletal tumors. Radiol Clin North Am 31: 425-447.
- Bloem JL, Kroon HM (1993) Imaging of bone and soft tissue tumors: Osseous lesions. Radiol Clin North Am 31: 2761-2787.

- Bergovec M, Kubat O, Smerdelj M, Seiwerth S, Bonevski A, et al. (2015) Epidemiology of musculoskeletal tumors in a national referral orthopedic department. A study of 3482 cases. Cancer Epidemiol 39: 298-302.
- Woertler K (2003) Benign bone tumors and tumor-like lesions: Value of cross-sectional imaging. Eur Radiol 13: 1820-1835.
- Gurney J, Swensen A, Bulterys M (1999) Malignant bone tumors. Cancer incidence and survival among children and adolescents: United States SEER Program 1975-1995. In: Ries L, Smith MA, Gurney JG, Linet M, Tamra T, Young JL, Bunin GR, National Cancer Institute: SEER Program, 99-110.
- 16. Subbarao K (2012) Benign tumors of bone. 2.
- 17. Berquist TH (1993) Magnetic resonance imaging of primary skeletal neoplasms. Radiol Clin North Am 31: 411-424.
- Carmargo OP, Croci AT, Oliveira CR, Baptista AM, Caiero MT (2005) Functional and radiographic evaluation of 214 aggressive benign bone lesions treated with curettage, cauterization, and cementation: 24 years of follow-up. Clinics 60: 439-444.

