

Iournal of Infectious Diseases and Epidemiology

CASE REPORT

Liver Abscess and Septic Pulmonary Dissemination by Klebsiella pneumoniae in a Hispanic Male: A Case Report

Jorge Cardenas¹, Galit Balayla² and Carlos I Bustamante^{3*}

¹University of Miami Miller School of Medicine, USA

²Central University of Venezuela Luis Razetti School of Medicine, Venezuela 3Aventura Hospital Medical Center, USA



*Corresponding authors: Carlos I Bustamante, MD, Aventura Hospital Medical Center, Edelstein-Bustamante PA, 20814 W Dixie Highway, Aventura, Florida 33180, USA

Abstract

Klebsiella pneumoniae invasive syndrome (KPIS) is a life-threatening condition with rising incidence across the globe. It is characterized by a monobacterial primary pyogenic liver abscess with or without additional dissemination. Some of the possible metastatic complications include endophthalmitis, lung nodules, meningitis, and potentially inflammation of any organ. Despite the wide distribution of common K. pneumoniae, invasive syndrome is often overlooked due to low incidence of hypervirulent strains, which usually affect immunocompetent or diabetic, young individuals from Asian descent without any underlying biliary or abdominal pathology. In this article we present an unusual case of a 53-year-old Hispanic male in South Florida, USA who presented with acute onset of shortness of breath, fever, and diarrhea. His workup revealed a monobacterial K. pneumoniae pyogenic liver abscess complicated with bacteremia and septic pulmonary nodules. This presentation is highly suggestive of K. pneumoniae invasive syndrome. The abscess was inaccessible for drainage but it was successfully treated with a 4-week course of ceftriaxone and a complete recovery was documented. Awareness of K. pneumoniae invasive syndrome is paramount, as its presentation can be atypical or can be mistaken with other infections or malignancies. Early recognition is expected to reduce mortality and other complications, particularly when involving multiple organs and systems.

Keywords

Klebsiella pneumoniae, Hypervirulent, Liver abscess, Lung nodules, Sepsis

Introduction

Klebsiella pneumoniae is a gram-negative, non-mo-

tile, capsulated bacillus [1] from the Enterobacteriaceae family. It is a common cause of respiratory and urinary tract disease in the nosocomial setting and in immunocompromised patients [2,3]. However, in the past decades the emergence of hypervirulent K. pneumoniae (hvKp) isolates has been concerning due to its life-threatening presentation and worldwide dissemination. As opposed to conventional K. pneumoniae (cKp), hvKp strains are frequently community-acquired [4] and occur in immunocompetent, middle-aged individuals often from Asian descent [5], although there have been a few reports of this strain among other ethnicities. These strains produce a syndrome characterized by a primary pyogenic liver abscess with or without additional metastatic complications like endophthalmitis, lung nodules and meningitis.

We present a case of a 53-year-old Hispanic male in South Florida, USA, with a clinical presentation suggestive of K. pneumoniae invasive syndrome (KPIS), complicated with septic pulmonary metastasis. We hope this article assists clinicians in their decision-making process and allows them to sooner consider this clinical entity as part of their differential diagnosis, since it can mimic other infections or malignancies. An additional review was performed to complement our case presentation.

Case Description

A 53-year-old otherwise healthy Hispanic male from Colombia arrived at the emergency department presenting a 3 day history of progressive shortness of

LIBRARY

Citation: Cardenas J, Balayla G, Bustamante CI (2020) Liver Abscess and Septic Pulmonary Dissemination by Klebsiella pneumoniae in a Hispanic Male: A Case Report. J Infect Dis Epidemiol 6:171. doi. org/10.23937/2474-3658/1510171

Accepted: November 02, 2020: Published: November 04, 2020

Copyright: © 2020 Cardenas J, et al. This is an open-access article distributed under the terms of the Creative Commons Attribution License, which permits unrestricted use, distribution, and reproduction in any medium, provided the original author and source are credited.

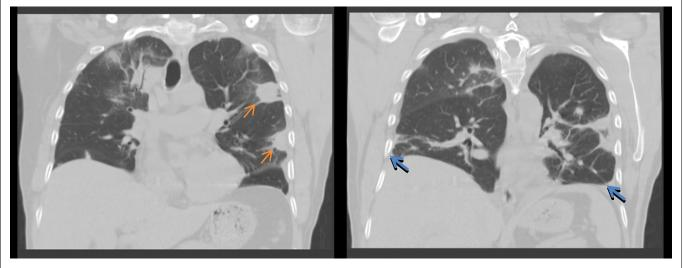

Figure 1: CT chest without contrast. Multiple bilateral pulmonary nodules with hazy surrounding ground-glass opacities (orange arrows) and pleural effusions bilaterally (blue arrows).

Gentamicin	S	MIC <= 1
Ceftriaxone	S	MIC <= 1
Tobramycin	S	MIC <= 1
Amikacin	S	MIC <= 2
Levofloxacin	S	MIC <= 0.12
Ampicillin Sulbactam	S	MIC 4
Ceftazidime	S	MIC <= 1
Cefepime	S	MIC <= 1
Cefoxitin	S	MIC <= 4
Piperacillin Tazobactam	S	MIC <= 4
Meropenem	S	MIC <= 0.25

Table 1: Liver biopsy culture and susceptibilities.

breath, non-productive cough, subjective fever, nausea, vomiting, and watery diarrhea, initially treated at another center with amoxicillin/clavulanate with no improvement. Past medical history includes diverticulosis and polypectomy 3 years prior (unavailable histology). The patient is married and sexually active with male partner. Reports occasional marijuana use, but no pets or recent travel. On admission, physical examination was remarkable for tachycardia (135 bpm), fever (T-max 102.7 °F), pulse oximetry 95% on room air, bilateral decrease in breath sounds, and mild tenderness to deep palpation in left lower quadrant (LLQ). No guarding or rebound. Laboratories: Hemoglobin (13.3 g/dL); WBC (3,200/µl); lymphopenia (6%); thrombocytopenia (67,000/µl); hyperglycemia (171 mg/dL); lactate (1.93 mmol/L); procalcitonin (4.39 ng/mL); urinalysis showed sub-nephrotic range proteinuria (500 mg/dL). HIV, Influenza A & B, Mycoplasma, Legionella, stool studies were negative. On imaging, chest X-ray showed infiltrates in left midlung and right perihilar marks. He was admitted in the context of a sepsis and community-acquired pneumonia and was treated empirically with ceftriaxone and oral azithromycin. Abdominal ultrasound showed right liver lobe with heterogeneous mass (up to 2.3 cm) and CT chest confirmed bilateral pulmonary nodules with ground-glass opacities, mediastinal lymphadenopathy, and bilateral pleural effusion (Figure 1). TTE and CT brain scan were normal. Empiric antibiotics were later switched to cefepime.

On day 3, blood cultures grew pan-susceptible *K. pneumoniae*. Patient was hospitalized for 9 days and workup included a CT-guided liver biopsy, also positive for pan-susceptible *K. pneumoniae* (culture susceptibilities in Table 1) and atypical glands with necrosis and acute inflammatory exudate. Because of multilocularity and location, a decision was made not to perform percutaneous drainage (Figure 2). Genomic testing was not available at our institution, but the clinical course was highly suggestive of KPIS and therefore it was decided to continue treatment for this entity.

Despite his initial convoluted presentation, the patient continued to improve from a clinical and paraclinical standpoint and was discharged with a Peripheral Inserted Central Catheter (PICC). Cefepime was discontinued - after 9 days as inpatient- and Ceftriaxone was scheduled for 4 weeks in total as an outpatient. One month after discharge, he was seen at the infectious disease clinic for follow up where he continued to show persistent clinical and radiologic improvement as per CT chest, abdomen and pelvis.

Discussion

K. pneumoniae is commonly found in the nosocomial setting and in immunocompromised hosts. However, a new community-acquired and hypervirulent strain was reported in Taiwan in 1986. Since then, it has been recognized globally as a cause of a life-threatening infection in immunocompetent or diabetic hosts [1,6].

Although there is no established definition of KPIS [7,8], it is classically described as a clinical syndrome

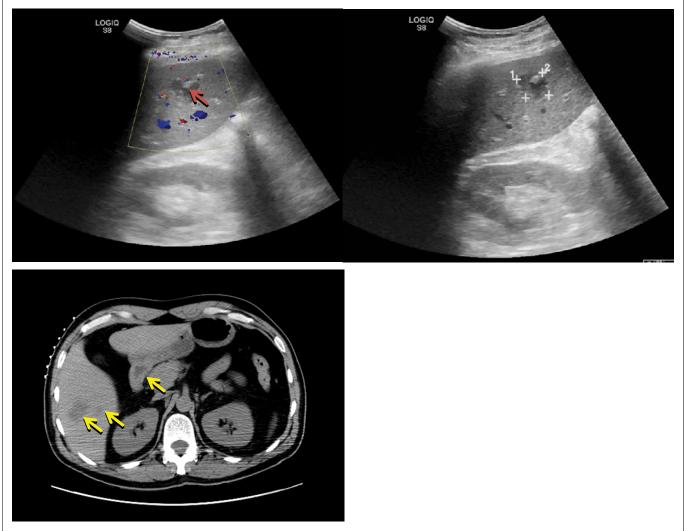

Figure 2: Abdominal ultrasound & CT abdomen with contrast. Several cystic liver masses, largest measuring 3.6 cm on CT (yellow arrows), and 2.3 cm on ultrasound (red arrow).

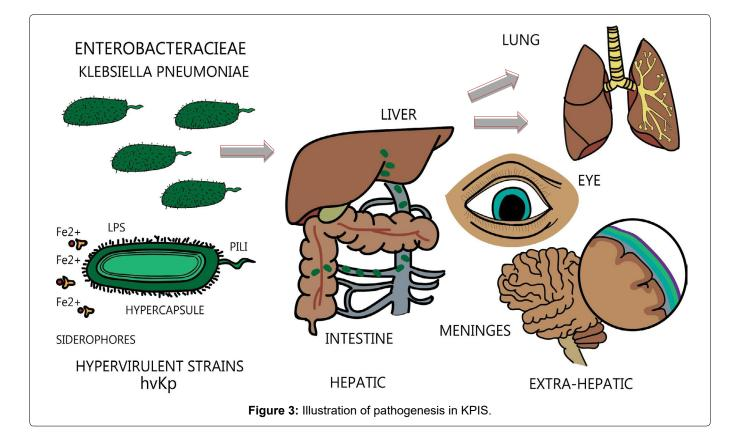

characterized by a monomicrobial pyogenic liver abscess with or without extrahepatic seeding in the absence of previous biliary disease, intra-abdominal infection or recent intra-abdominal surgery [9,10]. The pathogen's source is generally the gastrointestinal tract and is acquired through fecal-oral transmission [11,12]. After colonization, enteric bacteria are believed to translocate through the portal venous circulation [10] into the liver. Intestinal colonization may serve as a reservoir for pathogenic strains although evidence can be discordant [13,14] (Figure 3).

Virulence is determined by capsular antigens which grant the pathogen unique hypermucoviscous properties and enables it to avert phagocytosis from the host [15-17]. A specific genomic profile upregulates capsular antigens, such as the mucosity-associated gene A (*magA*) and the regulator of mucoid phenotype (*rmpA*) gene [18]. Other virulent factors such as siderophores, pili and lipopolysaccharide are thought to be mediated through other genes and are less influential in bacterial virulence, as compared to the hypercapsule [19]. In our study, no genomic profile was performed which limited the microbiological confirmation, despite having highly suggestive clinical presentation.

This syndrome has been reported more frequently among Asians and diabetics, yet the reason for this remains unknown. It is hypothesized that diabetes decreases the host's immune response, inhibiting phagocyte chemotaxis and activation [20,21]. Increased incidence of K1/K2 hypervirulent strains in the Asian population, when compared to other ethnicities, has been reported. KPIS is rarely seen among Hispanics; however, some cases have been anecdotally reported in the United States -especially on recent travelers abroad [5,22,23] increasing the relevance of this case.

Despite their aggressive behavior, nearly all hvKp strains are susceptible to most broad-spectrum antibiotics, including beta-lactams [24]. Some reports show coexistence of extended-spectrum beta lactamases (ESBL) or carbapenem-resistance with hvKp isolates [14,21] which may be attributable to its genomic flexibility. Previous or regular use of antibiotics is related to increased *Klebsiella* colonization and may increase the risk for community-acquired antibiotic resistance strains of hvKp [25,26]. Nonetheless, the large majority of species causing pyogenic liver abscess exhibit a favorable susceptibility profile, as seen in our case.

KPIS presentation can mimic that of many malignancies and mycobacterial infections and initial clinical suspicion is difficult [2,27]. However, it must be considered in a patient with liver abscess and extrahepatic seeding. Endogenous endophthalmitis due to *K. pneumoniae* is widely reported in the literature [28-31]. Other manifestations include pulmonary involvement [32] with lung abscess [33] and ARDS [34], meningitis [35], necrotizing fasciitis [36], vertebral discitis [37], multifocal osteomyelitis [38], prostate abscess [39], splenic, neck, cerebral, and psoas muscle abscesses, otitis media, and arthritis [40]. In our case, the patient presented with liver abscess and septic pulmonary embolism which is considered in the literature as a rare extrahepatic complication [41]. Nonetheless, from our own unpublished data, pulmonary involvement is comparable to the frequency of distant seeding to the eye (24 and 22%, respectively), in individuals with KPIS in the Americas.

Imaging and bacterial isolation are the mainstay of diagnosis. A positive string test is thought to be highly sensitive [34], whereas genotypic testing is more specific and can be performed when clinical presentation is suggestive of KPIS [11]. A possible coexistence with colorectal carcinoma (CRC) is concerning and appropriate screening may be considered [42].

Standard of care is similar to conventional pyogenic liver abscess: broad spectrum antibiotics and drainage [6]. Third generation cephalosporins are generally favored over first generation, whereas percutaneous access is favored over surgical removal, unless the abscess is multifocal, loculated and large, and percutaneous access has failed [43]. Metastatic complications are managed separately depending on the affected organ and details go beyond the scope of this article.

Mortality rate, yet variable, is reported to be 2.8-8% in non-metastatic forms and up to 30% with extrahepatic seeding [44-46]. Once the infection is cleared, relapse after treatment is exceptional [39].

Conclusions

K. pneumoniae invasive syndrome is a rare clinical entity caused by *K. pneumoniae* often found in Asians, diabetics or otherwise immunocompetent individuals with no underlying hepatobiliary pathology. This must be included in the differential diagnosis of a patient with acute to subacute presentation of liver abscess and extrahepatic involvement, even in patients that have not traveled to Asia or are of non-Asian descent. Our case is limited by incomplete testing which inflicts bias to diagnosis. Nonetheless, we consider that the presentation is highly suggestive of KPIS and we can only hope that it serves as an example for future physicians to consider this condition sooner.

Acknowledgments

Dr. Maria Elisa Campos for her invaluable contribution to the illustrations in this article.

Funding/Conflict of Interest

This research did not receive any specific grant from funding agencies in the public, commercial or non-forprofit sectors. The authors declare no conflict of interest.

References

- 1. Qian Y, Wong C, Lai S, Lin Z, Zheng W, et al. (2016) Klebsiella pneumoniae invasive liver abscess syndrome with purulent meningitis and septic shock: A case from mainland China. World J Gastroenterol 22: 2861-2866.
- Evangelista V, Gonçalves CV, Almeida R, Heriques C, Baptista AM, et al. (2018) Klebsiella pneumoniae invasive syndrome. Eur J Case Rep Intern Med 5: 000800.
- Siu L, Yeh K, Lin J, Fung C, Chang F (2012) Klebsiella pneumoniae liver abscess: A new invasive syndrome. Lancet Infect Dis 12: 881-887.
- Hyun M, Lee J, Ryu S, Ryoo N, Kim H (2019) Antibiotic resistance and clinical presentation of health care-associated hypervirulent Klebsiella pneumoniae infection in Korea. Microb Drug Resist 25: 1204-1209.
- Fazili T, Sharngoe C, Endy T, Kiska D, Javaid W, et al. (2016) Klebsiella pneumoniae liver abscess: An emerging disease. Am J Med Sci 351: 297-304.
- Oikonomou K, Aye M (2017) Klebsiella pneumoniae liver abscess: A case series of six asian patients. Am J Case Rep 18: 1028-1033.
- Martin R, Bachman M (2018) Colonization, infection, and the accessory genome of Klebsiella pneumoniae. Front Cell Infect Microbiol 8: 4.
- Shi Y, Wang Y, Wang Y, Liu H, Shi X, et al. (2019) Metastatic infection caused by hypervirulent Klebsiella pneumonia and co-infection with Cryptococcus meningitis: A case report. World J Clin Cases 7: 3812-3820.
- Coutinho R, Visconde M, Descio F, Nicoletti A, Pinto F, et al. (2014) Community-acquired invasive liver abscess syndrome caused by a K1 serotype Klebsiella pneumoniae isolate in Brazil: A case report of hypervirulent ST23. Mem I Oswaldo Cruz 109: 970-971.
- 10. Hoh C, Tan Y, Gan Y (2019) Protective role of kupffer cells and macrophages in Klebsiella pneumoniae-induced liver abscess disease. Infect Immun 87: e00369-e00419.
- 11. Nadasy K, Domiati-Saad R, Tribble M (2007) Invasive Klebsiella pneumoniae syndrome in North America. Clin Infect Dis 45: 25-28.
- Zhang S, Yang G, Ye Q, Wu Q, Zhang J, et al. (2018) Phenotypic and genotypic characterization of Klebsiella pneumoniae isolated from retail foods in China. Front Microbiol 9: 289.
- Kim J, Jeong Y, Lee C, Kim S, Yoon Y, et al. (2020) Characteristics of Klebsiella pneumoniae Isolates from stool samples of patients with liver abscess caused by hypervirulent K. pneumoniae. J Korean Med Sci 35: e18.
- 14. Chung D (2020) Hypervirulent Klebsiella pneumoniae: Liver abscess isolates versus intestinal flora. J Korean Med Sci 35: e28.
- 15. Liu C, Guo J (2019) Hypervirulent Klebsiella pneumoniae (hypermucoviscous and aerobactin positive) infection over 6 years in the elderly in China: Antimicrobial resistance patterns, molecular epidemiology and risk factor. Ann Clin Microbiol Antimicrob 18: 4.
- 16. Jun J (2018) Klebsiella pneumoniae liver abscess. Infect Chemother 50: 210-218.
- Fang C, Chuang Y, Shun C, Chang S, Wang J (2004) A novel virulence gene in Klebsiella pneumoniae strains causing primary liver abscess and septic metastatic complications. J Exp Med 199: 697-705.

- Shi Q, Lan P, Huang D, Hua X, Jiang Y, et al. (2018) Diversity of virulence level phenotype of hypervirulent Klebsiella pneumoniae from different sequence type lineage. BMC Microbiol 18: 94.
- Luo Y, Wang Y, Ye L, Yang J (2014) Molecular epidemiology and virulence factors of pyogenic liver abscess causing Klebsiella pneumoniae in China. Clin Microbiol Infect 20: 818-824.
- 20. Braiteh F, Golden M (2007) Cryptogenic invasive Klebsiella pneumoniae liver abscess syndrome. Int J Infect Dis 11: 16-22.
- 21. Su S, Siu L, Ma L, Yeh K, Fung C, et al. (2007) Community-acquired liver abscess caused by serotype K1 Klebsiella pneumoniae with CTX-M-15-type extended-spectrum-lactamase. Antimicrob Agents Chemother 52: 804-805.
- 22. Shon A, Bajwa R, Russo T (2013) Hypervirulent (hypermucoviscous) Klebsiella pneumoniae: A new and dangerous breed. Virulence 4: 107-118.
- Cubero M, Grau I, Tubau F, Pallarés R, Dominguez M, et al. (2016) Hypervirulent Klebsiella pneumoniae clones causing bacteraemia in adults in a teaching hospital in Barcelona, Spain (2007-2013). Clin Microbiol Infect 22: 154-160.
- 24. Lu Y, Feng Y, McNally A, Zong Z (2018) The occurrence of colistin-resistant hypervirulent Klebsiellapneumoniae in China. Front Microbiol 9: 2568.
- 25. Amraie H, Shakib P, Rouhi S, Bakhshandeh N, Zamanzad B (2014) Prevalence assessment of magA gene and antimicrobial susceptibility of Klebsiella pneumoniae isolated from clinical specimens in Shahrekord, Iran. Iran J Microbiol 6: 311-316.
- 26. Rodriguez-Villar S, Fife A, Baldwin C, Warne R (2019) Antibiotic-resistant hypervirulent Klebsiella pneumoniae causing community- acquired liver abscess: An emerging disease. Oxford Med Case Rep 2019: omz032.
- 27. Wang C, Sun C, Jiang J, Tsai M (2016) Tumor-like liver abscess mimicking malignancy with lung metastases in a patient with acute renal failure. Medicine 95: e3145.
- 28. Ghiam B, Israelsen P, Wang A, Grob S, Esfahani M (2019) Klebsiella pneumoniae endogenous endophtalmitis presenting as orbital cellulitis. GMS Ophtalmol Cases 9.
- 29. Wang F, Tao Y, Sun B, Tong ZH (2019) Endogenous Klebsiella pneumoniae endopthalmitis associated with Klebsiella pneumoniae pneumonia: 3 cases reports and literature review. Zhonghua Jie He He Hu Xi Za Zhi 42: 438-443.
- 30. Fujita M, Takahashi A, Imaizumi H, Hayashi M, Okai K, et al. (2019) Endogenous endophthalmitis associated with pyogenic liver abscess caused by Klebsiella pneumoniae. Int Med 58: 2507-2514.
- 31. Seo R, Kudo D, Gu Y, Yano H, Aoyagi T, et al. (2016) Invasive liver abscess syndrome caused by Klebsiella pneumoniae with definite K2 serotyping in Japan: A case report. Surg Case Rep 2: 72.
- Wang B, Zhang P, Li Y, Wang Y (2019) Klebsiella pneumoniae-induced multiple invasive abscesses. Medicine 98: e17362.
- Matias M, Santos D, Dias M, Carvalho P, Santos A, et al. (2019) Community-acquired Klebsiella pneumoniae liver abscess: A case complicated by metastatic lung abscesses. Pulmonology 26: 176-178.
- 34. Gupta A, Bhatti S, Leytin A, Epelbaum O (2018) Novel complication of an emerging disease: Invasive Klebsiella pneumoniae liver abscess syndrome as a cause of acute respiratory distress syndrome. Clin Pract 8: 1021.

- 35. Qian Y, Wong C, Lai S, Chen H, He X, et al. (2016) A retrospective study of pyogenic liver abscess focusing on Klebsiella pneumoniae as a primary pathogen in China from 1994 to 2015. Sci Rep 6: 38587.
- Ng D, Frazee B (2015) Necrotizing fasciitis caused by hypermucoviscous Klebsiella pneumoniae in a Filipino Female in North America. West J Emerg Med 16: 165-168.
- 37. Setsu T, Tsuchiya A, Yamagiwa S, Terai S (2017) Invasive liver abscess syndrome caused by Klebsiella pneumoniae. Int Med 56: 3121-3122.
- 38. Sturm E, Tai A, Lin B, Kwong J, Athan E, et al. (2018) Bilateral osteomyelitis and liver abscess caused by hypervirulent Klebsiella pneumoniae- a rare clinical manifestation (case report). BMC Infect Dis 18: 380.
- Liao C, Yang Y, Yeh Y, Ben R, Lee C, et al. (2016) Invasive liver abscess syndrome predisposed by Klebsiella pneumoniae related prostate abscess in a nondiabetic patient: A case report. BMC Res Notes 9: 395.
- Ku Y, Chuang Y, Yu W (2008) Clinical spectrum and molecular characteristics of Klebsiella pneumoniae causing community-acquired extrahepatic abscess. J Microbiol Immunol Infect 41: 311-317.

- 41. Chou D, Wu S, Chung K, Han S (2015) Septic pulmonary embolism caused by a Klebsiella pneumoniae liver abscess: Clinical characteristics, imaging findings, and clinical courses. Clinics 70: 400-407.
- 42. Mohan B, Meyyur Aravamudan V, Khan S, Chandan S, Ponnada S, et al. (2019) Prevalence of colorectal cancer in cryptogenic pyogenic liver abscess patients. Do they need screening colonoscopy? A systematic review and meta-analysis. Dig Liver Dis 51: 1641-1645.
- 43. Chan T, Lauscher J, Chan A, Law C, Karanicolas P (2018) Hypermucoviscous Klebsiella pneumoniae liver abscess requiring liver resection. BMJ Case Rep.
- 44. Abi M, Chaitra S, Nabarro L, George M, Balaji V (2018) Hypervirulent, regulator of mucoid phenotype a positive Klebsiella pneumoniae liver abscess. J Glob Infect Dis 10: 30-31.
- 45. Choby J, Howard-Anderson J, Weiss D (2019) Hypervirulent Klebsiella pneumoniae - clinical and molecular perspectives. J Int Med 287: 283-300.
- 46. Rafat C, Messika J, Barnaud G, Dufour N, Magdoud F, et al. (2018) Hypervirulent Klebsiella pneumoniae, a 5-year study in a French ICU. J Med Microbiol 67: 1083-1089.

