Kumar. Clin Med Img Lib 2020, 6:147 DOI: 10.23937/2474-3682/1510147

> Volume 6 | Issue 3 Open Access



Clinical Medical Image Library

IMAGE ARTICLE

Vitamin-K Dependent Protein Deficiency and Pseudoxanthoma Elasticum

Manish Kumar*

Department of Critical Care Medicine, Oman

*Corresponding author: Manish Kumar, Department of Critical Care Medicine, Oman



27-year-old male referred from Dental clinic, due to asymptomatic incidental abnormal coagulation parameters.

Clinical examination showed loose skin folds of axilla, anterior abdominal wall and chest which were suggestive of Pseudoxanthoma Elasticum. Rest systemic examinations WNL. Patient has similar family history.

Coagulation profile showed PT-46 seconds, (control 12.50), INR 4.64 seconds, APTT 61.30 seconds (control 23.80), Mixing Studies-PT 13.8 seconds, PTT-29.7 Seconds.

Factor-VII-12.00%, Factor-XIII-113.10U/DL, Factor-V-73.00 seconds, Factor-IX-21 seconds, Rest laboratory tests were normal. Patient was diagnosed with

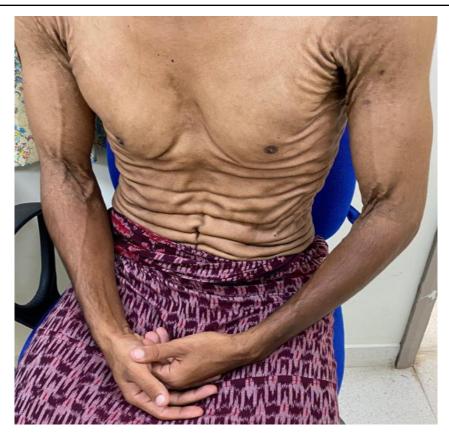

Figure 1: Patient was diagnosed with multiple coagulation factor deficiency.



Citation: Kumar M (2020) Vitamin-K Dependent Protein Deficiency and Pseudoxanthoma Elasticum. Clin Med Img Lib 6:147. doi.org/10.23937/2474-3682/1510147

Accepted: July 23, 2020; **Published:** July 25, 2020

Copyright: © 2020 Kumar M. This is an open-access content distributed under the terms of the Creative Commons Attribution License, which permits unrestricted use, distribution, and reproduction in any medium, provided the original author and source are credited.

DOI: 10.23937/2474-3682/1510147 ISSN: 2474-3682

multiple coagulation factor deficiency Figure 1 and Figure 2.

There is a known association of VKDPD and Pseudoxanthoma Elasticum due to Gamma Glutamyl Carboxylase (GGCX) mutation. This patient has Gamma Glutamyl Carboxylase (GGCX) mutation which led to VKDPD & PXE!

If he bleeds, needs factor replacement with a PPC (4-Factor), not Vitamin-K. No need for prophylactic treatment as he is not bleeding phenotype.

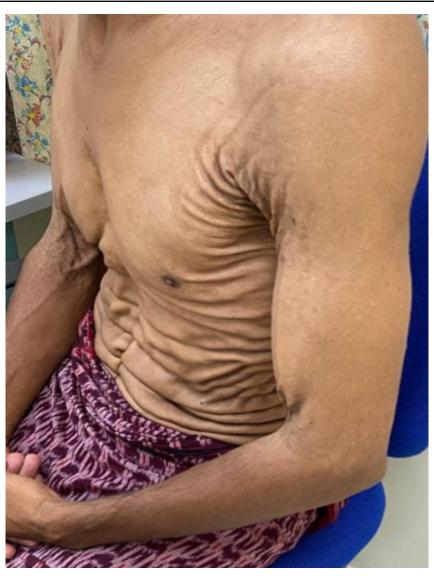

Figure 2: Patient was diagnosed with multiple coagulation factor deficiency.

