O'Brien et al. Clin Med Img Lib 2023, 9:222

DOI: 10.23937/2474-3682/1510222

Volume 9 | Issue 2 Open Access



Clinical Medical Image Library

ESSENTIAL IMAGES

Progression and Resolution of a Post-Traumatic Pleurocutaneous Fistula

Benjamin O'Brien, BS1*, Aidan Farrell, BS1 and Pranav N Shah, MD2

¹Hackensack Meridian School of Medicine, Metro Blvd, Nutley, NJ, USA

²Jersey Shore University Medical Center, Neptune, NJ, USA

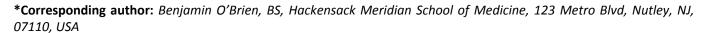

A 45-year-old female with no known past medical history presented to the trauma unit as an unrestrained passenger in a motor vehicle accident. On arrival, her GCS was 8 and she was intubated. Focused Assessment with Sonography for Trauma (FAST) exam was negative, but initial chest imaging (Figure 1A and Figure 1B) revealed right-sided fractures of the first through seventh ribs, a fracture of the left first rib with bilateral consolidations, and a small right-sided hemopneumothorax. Further imaging showed hepatic vascular injury, Grade 2 splenic injury, Grade 5 renal injury, and a non-displaced fracture of the right L5 transverse process.

X-Ray eight hours later showed subcutaneous emphysema of the right chest wall (Figure 2A), with corresponding computed tomography (CT) showing worsening of the right-sided pneumothorax, as well as an intercostal pleurocutaneous fistula along the anterior superior chest wall (Figure 2B). A right-sided chest tube was then placed, and daily X-rays were performed to assess for resolution of the fistula (Figure 3). Within 12 hours improvement was seen, and within 36 hours the subcutaneous emphysema was nearly resolved (Figure 4).

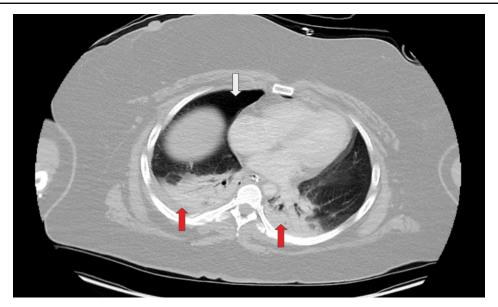

Figure 1A: Axial CT with contrast shows right-sided pneumothorax (white arrow) and bilateral layering consolidations (red arrows).



Citation: O'Brien B, Farrell A, Shah PN (2023) Progression and Resolution of a Post-Traumatic Pleurocutaneous Fistula. Clin Med Img Lib 9:222. doi.org/10.23937/2474-3682/1510222

Accepted: July 31, 2023; Published: August 02, 2023

Copyright: © 2023 O'Brien B, et al. This is an open-access content distributed under the terms of the Creative Commons Attribution License, which permits unrestricted use, distribution, and reproduction in any medium, provided the original author and source are credited.

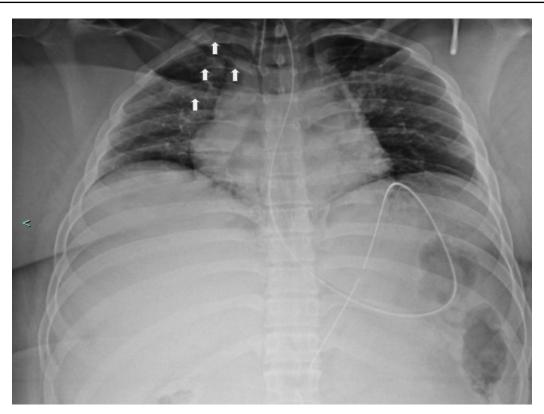

Figure 1B: Portable chest X-ray shows fractures of the right second through fourth ribs (white arrows). Corresponding CT (Figure 1A) confirmed fractures of the right first through seventh ribs, left first rib, and right L5 transverse process.

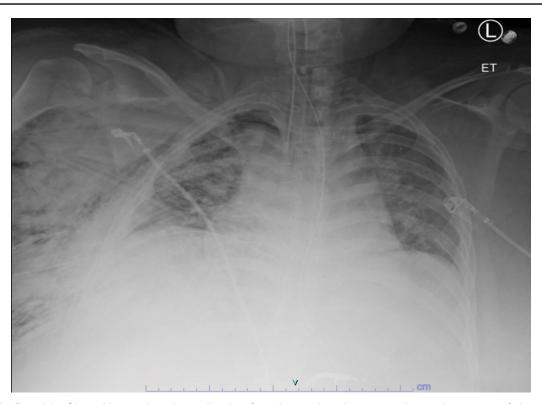

Figure 2A: Portable Chest X-ray taken immediately after chest tube placement shows the extent of the right-sided subcutaneous emphysema.



DOI: 10.23937/2474-3682/1510222 ISSN: 2474-3682

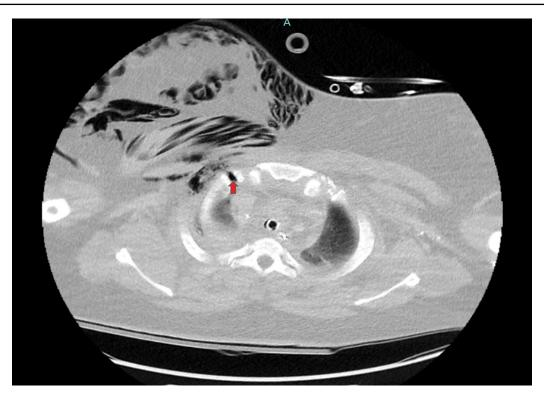

Figure 2B: Axial CT with contrast shows the right-sided pleurocutaneous fistula (red arrow) with resulting subcutaneous emphysema of the right chest.

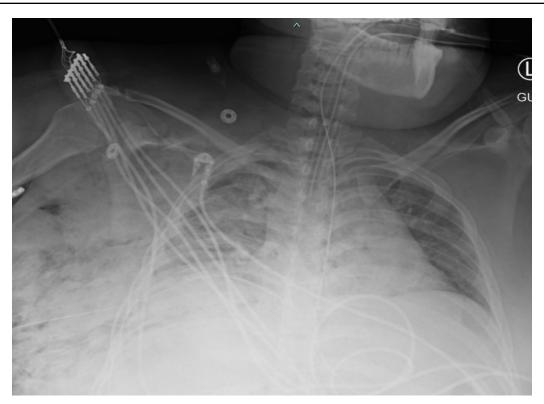

Figure 3: Portable chest X-ray taken 12 hours after chest tube placement shows improvement of right-sided subcutaneous emphysema.

DOI: 10.23937/2474-3682/1510222 ISSN: 2474-3682

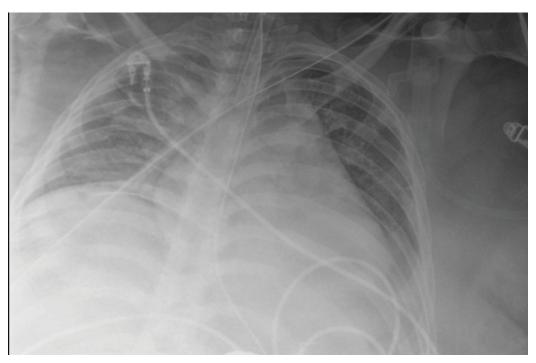

Figure 4: Portable Chest X-ray 36 hours after chest tube placement shows near total resolution of the right-sided subcutaneous emphysema.