Mada et al. Clin Med Rev Case Rep 2018, 5:224

DOI: 10.23937/2378-3656/1410224

Volume 5 | Issue 7 Open Access



**CASE REPORT** 

# A Case of Rhizopus Keratitis

Pradeep Kumar Mada<sup>1\*</sup>, Gabriel Castano<sup>2</sup>, Marithe G Gutierrez-Roberts<sup>3</sup> and Andrew Stevenson Joel Chandranesan<sup>4</sup>

<sup>1</sup>Internal Medicine Department, Texas Health Presbyterian Hospital, Dallas, USA

<sup>2</sup>Pediatrics department, UT Health Sciences Center, San Antonio, USA

<sup>3</sup>Ophthalmology Department, Louisiana State University Health Sciences Center, Shreveport, USA

<sup>4</sup>Infectious Diseases Department, Louisiana State University Health Sciences Center, Shreveport, USA





Mycotic keratitis has been reported from many different parts of the world, with a worldwide incidence varying from 17% to 36% in various studies [1]. It is particularly common in tropical areas, where the incidence ranges between 14%-40% of all ocular mycoses [2]. Early diagnosis is highly important in every patient with the corneal lesion because infectious keratitis caused by various organisms such as bacteria, viruses, fungi, or Acanthamoeba the leading cause of monocular blindness. Rapid and aggressive treatment is needed to halt disease progression and prevent vision loss. More than 50% of infectious keratitis cases are fungal keratitis (FK), especially in the developing countries [3]. FK develops very rapidly, and easily induces corneal perforation, which usually requires surgical intervention. Therefore, accurate diagnosis in the early stages is important for better treatment of infectious keratitis [4].

Among the important predisposing factors related to corneal ulcer are trauma (generally with plant materials), chronic ocular surface disease, contact lens usage, ocular surgery, corneal anesthetics abuse, diabetes mellitus, vitamin deficiency and immune deficiencies. Treatment remains limited by the scarcity of effective antifungal drugs and the emerging resistant organisms. Therefore, establishing a rapid, reliable method to diagnose fungal keratitis, as well as understanding the etiological and epidemiological characteristics of keratitis, is significant for early diagnosis, effective treatment,

and prognosis. An effective DNA extraction method from corneal scrapings and multiplex polymerase chain reaction (PCR) should be established to identify the predominant pathogens [5].

We describe a case of poly-microbial keratitis caused by *Rhizopus* and *Morganella* precipitated by trauma in a 64-year-old hypertensive female patient. She was presented with hypopyon and was treated with six week course of oral Isavuconazole and topical tobramycin with resolution of hypopyon. Because of the delay of seeking medical care immediately, corneal scarring was observed and corneal grafting was required to restore vision.

## Case

64-year-old female with history of hypertension presented with two weeks duration of right eye blurry vision, watery discharge and foreign body sensation preceded by eye trauma. Three weeks prior to the admission, while sitting outside of her house, watching her grandson playing basketball, a tiny invisible particle got into her right eye and she developed irritation of eye and watery discharge. She presented to our hospital after one week when her right eye irritation persisted, developed redness and blurry vision. Patient denied history of runny nose, pain on eye movements, dental problems, dry eye or dry mouth. She denied of contact lens use or swimming. She also denied having headaches, fever, night sweats, cough, dyspnea, chest pain, abdominal pain, rash, diarrhea or joint pains. She was afebrile



Citation: Mada PK, Castano G, Gutierrez-Roberts MG, Chandranesan ASJ (2018) A Case of Rhizopus Keratitis. Clin Med Rev Case Rep 5:224. doi.org/10.23937/2378-3656/1410224

Accepted: July 23, 2018: Published: July 25, 2018

**Copyright:** © 2018 Mada PK, et al. This is an open-access article distributed under the terms of the Creative Commons Attribution License, which permits unrestricted use, distribution, and reproduction in any medium, provided the original author and source are credited.

**Table 1:** External Exam. External eye exam findings on admission.

	Right eye	Left eye
Vision acuity	20/100	20/80
Tonometry	Deferred	21
Ocular movements	Full and intact	Full and intact
Pupils	Hazy view	Normal in size, reactive to light
Count fingers	Full and intact	Full and intact

**Table 2:** Slit lamp exam findings on admission.

	Right eye	Left eye
Lends/lids/lashes	Clean and without defect	Clean and without defect
Cortical spokes	3+ injection, 2+ chemosis	Clear
Keratometry	$3.2 \times 3.1$ circular epi defect centrally connected to a $3.5 \times 3.6$ epi defect inferior that one. + descemet folds + haze	Clear and quiet
Anterior chamber	3+ cells/flare, 45% hypopyon	Quiet and deep
Iris	Without defect	Without defect
Lens	Nuclear sclerosis grade 2	Nuclear sclerosis grade 2

Table 3: External eye exam findings on discharge.

	Right eye	Left eye	
Vision acuity	20/150	20/40	
TA (tono)	Deferred	21	
Ocular movements	Full and intact	Full and intact	
Pupils	Reactive to light	Normal, reactive to light	
Count fingers	Full and intact	Full and intact	

**Table 4:** Slit lamp exam findings on discharge.

	Right eye	Left eye
Lens/lids/lashes	Normal	Normal
Cortical spokes	2+ injection	White and quiet
Keratometry	Dense membrane inferior 3.0 H × 2.5 mm with improvement from previous exams, fibrotic vessels and some active vessels in periphery	Clear
Anterior chamber	Hypopyon resolved	Deep and quiet
Iris	PS and irregularly shaped	Round and reactive
Lends	Nuclear sclerosis grade 2	Nuclear sclerosis

and hemodynamically stable. On exam, right periorbital swelling was present with active watery discharge from the right eye. Cornea was congested and pus is seen in the anterior chamber. There was no pain on ocular movements and no nystagmus. Physical exam findings on admission were described in Table 1 and Table 2.

External Exam: Table 1
Slit Lamp Exam: Table 2

## Corneal scrapings done

Direct microscopy showed fungal hyphal elements consistent with *Rhizopus* and cultures grew *Rhizopus* species and *Morganella morganii*. She was diagnosed with traumatic poly-microbial keratitis likely primary *Rhizopus* infection, secondarily infected with *Morganella* by rubbing of her eyes. CT sinuses was not done as the patient did not complain of sinus pain, runny nose or seasonal allergies. She was started on vancomycin 25 mg/ml, Tobramycin 14 mg/ml, Amphotericin 0.25% eye drops, one drop of each antibiotic every hour with 5 minute interval while awake and every two hours while asleep. She was also given prednisone 60 mg for 5 days for hypopyon. There was no improvement in redness

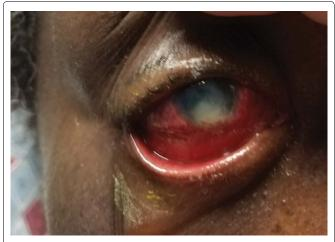

Figure 1: Severe chemosis and hypopyon on presentation.

with topical treatment for 10 days and her eye looked still congested and hypopyon was not resolved. We started on Isavuconazole orally 372 mg three time daily for 48 hours then 372 mg daily and continued on Amphotericin eye drops (Figure 1).

After 10 days of treatment, Patient's ulcer was slowly improved. On slit lamp exam, 10% hypopyon was seen and 1+ chemosis (Table 3 and Table 4). She was discharged

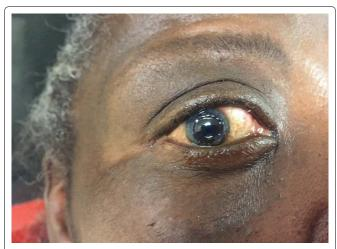

Figure 2: After corneal graft placement.

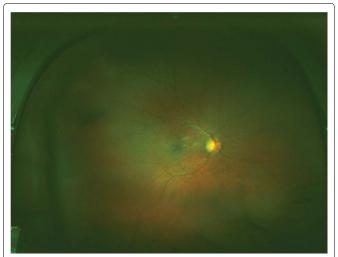

Figure 3: No significant abnormality present on funduscopic exam

with topical tobramycin and topical amphotericin to continue 4 times a day and Isavuconazole 372 mg daily to continue for 6 weeks. She was followed up by ophthalmology at outpatient clinic. At 3 month follow up, eye exam was as follows and she was microbiologically cured. However, since in the delay of seeking medical care initially, corneal scarring was observed and corneal grafting was required to restore vision (Figure 2, Figure 3).

### **Discussion**

Mycotic keratitis since its recognition in 1879 has emerged to be a major ophthalmic problem and important cause of ocular morbidity. The risk factors for FK are trauma, and topical corticosteroid use which facilitates the penetration of pathogens, and the popularization of topical antibiotics, which create an environment of lower competition among microorganisms on the ocular surface [6]. In a study done by Dan He, et al. 275 patients with fungal keratitis were examined. In those, 198 patients were diagnosed by positive fungal cultures. The sensitivity of fungal culture was 72.0% in this study. The most common isolated were *Fusaerium* (49.5%) followed by *Aspergillus* (18.6%), and *Candida* (12.4%). Only one case of *Rhizopus* was reported in this

study, representing 0.5% of all diseases. A similar study is done to assess the prevalence of fungal keratitis by Anup K. Ghosh, in a retrospective study over 7 years (2005 through 2011) at a tertiary care center in North India, *Rhizopus* was reported to be present in 0.3% of all cases [6,7].

Most patients with FK present with pain and redness in the eye, blurred vision, and sensitivity to light, and discharge from eyes. Complications of FK include corneal perforation, hypopyon formation, limbus or scleral involvement [8]. The disadvantages of fungal cultures are; low sensitivity and it is a time-consuming process, often takes a few weeks to grow fungi on solid media. The fastest way to get FK diagnosis is PCR testing which takes 2-3 hours. However it requires a specialized equipment that is not available in all centers. Direct microscopic detection of fungal structures by methylene blue staining in corneal scrapes is another fast and effective method for early diagnosis of fungal keratitis [9,10].

Current literature suggests a promising role of voriconazole in the treatment of fungal keratitis, and given its better penetration, this drug is purported to be a superior alternative to natamycin. A high microbiological cure rate can be achieved in eyes with fungal keratitis; however, therapeutic keratoplasty is often needed to achieve this objective [11].

On our through literature review, we found only three other Rhizopus keratitis cases. The first one was a 24-yearold man following a perforating injury of the cornea with a soil-contaminated screwdriver. The infection was documented by positive cultures from the corneal ulcer, anterior chamber and by histopathologic studies [12]. Second case of Rhizopus keratitis was a 48-year-old male presented after trauma from a metal wire. The patient was treated successfully with oral and topical voriconazole [13]. Third case was associated with contact lens wear. Although staining and cultures of the corneal scraping were negative for fungi, he was diagnosed with fungal keratitis based upon clinical presentation coupled with contact lens culture and response to antifungal therapy. Our case is also associated with minor ocular trauma similar to these three previous Rhizopus keratitis. However, it is unique, in our case that Morganella also grew in the culture, made it a polymicrobial keratitis. Authors believe that it is a case of Rhizopus keratitis secondarily infected by a gram negative Morganella probably by feco-ocular transmission by rubbing of eyes. We successfully used isavuconazole, which is a drug that has not been used before. Isavuconazole (prodrug Isavuconazonium sulfate) is approved for the treatment of invasive mucor infection based on historical controls [14].

While *Rhizopus* is known to cause a rapid and severe destruction of the extraocular and rhinocerebral soft tissues, the observation was that it behaves less aggressively in the cornea, perhaps due to a vascularity of this tissue [15]. Fungal cultures are the gold standard test for FK. If available, PCR testing is strongly recommended.

### References

- Shokohi T, Nowroozpoor-Dailami K, Moaddel-Haghighi T (2006) Fungal keratitis in patients with corneal ulcer in Sari, Northern Iran. Arch Iranian Med 9: 222-227.
- Punia R, Kundu R, Chander J, Arya SK, Handa U, et al. (2014) Spectrum of fungal keratitis: Clinicopathologic study of 44 cases. Int J Ophthalmol 7: 114-117.
- M Srinivasan, CA Gonzales, C George, Cevallos V, Mascarenhas JM, et al. (1997) Epidemiology and aetiological diagnosis of corneal ulceration in Madurai, south India. Br J Ophthalmol 81: 965-971.
- Zhao G, Zhai H, Yuan Q, Sun S, Liu T, et al. (2014) Rapid and sensitive diagnosis of fungal keratitis with direct PCR without template DNA extraction. Clin Microbial Infect 20: 776-782.
- Panda A, Satpathy G, Nayak N, Kumar S, Kumar A (2007) Demographic pattern, predisposing factors and management of ulcerative keratitis: Evaluation of one thousand unilateral cases at a tertiary care centre. Clin Experiment Ophthalmol 35: 44-50.
- Ghosh AK, Gupta A, Rudramurthy SM, Paul S, Hallur VK, et al. (2016) Fungal keratitis in north india: spectrum of agents, risk factors and treatment. Mycopathologia 181: 843-850.
- He D, Hao J, Gao S, Xue Wan, Wanting Wang, et al. (2016) Etiological analysis of fungal keratitis and rapid identification of predominant fungal pathogens. Mycopathologia 181: 75-82.

- Fernandes M, Vira D, Dey M, Tanzin T, Kumar N, et al. (2015) Comparison between polyicrobial and fungal keratitis: Clinical features, risk factors, and outcome. Am J Ophthalmol 160: 873-881.
- 9. Kuo M, Chang H, Cheng C, Chien CC, Fang PC, et al. (2012) A highly sensitive method for molecular diagnosis of fungal keratitis a dot hybridization assay. Ophthalmology 119: 2434-2442.
- Moemen D, Bedir T, Awad A, Ellayeh A (2015) Fungal keratitis: Rapid diagnosis using methylene blue stain. Egyptian Journal of Basic and Applied Sciences 2: 289-294.
- 11. Rogers G, Goins K, Sutphin J, Kitzmann A, Wagoner M (2013) Outcomes of treatment of fungal keratitis at the university of iowa hospitals and clinics: A 10-year retrospective analysis. Cornea 32: 1131-1136.
- Schwartz LK, Loignon LM, Webster RG Jr (1978) Posttraumatic phycomycosis of the anterior segment. Arch Ophthalmol 96: 860-863.
- Azari AA, Nehls S, Ghoghawala SY, Lee V, Kanavi MR, et al. (2013) Rhizopus keratitis following corneal trauma. JAMA Ophthalmology 131: 776.
- Donnelley MA, Zhu ES, Thompson GR (2016) Isavuconazole in the treatment of invasive aspergillosis and mucormycosis infections. Infection and Drug Resistance 9: 79-86.
- Badiee P, Nejabat M, Alborzi A, Keshavarz F, Shakiba E (2010) Comparative study of Gram stain, potassium hydroxide smear, culture and nested PCR in the diagnosis of fungal keratitis. Ophthalmic Res 44: 251-256.

