



## CASE REPORT

# Rare Stafne Bone Cavity in the Bilateral Ramus of the Mandible: A Case Report

**Cameron YS Lee, DMD, MD, PHD, MPH<sup>1,2\*</sup> and Kristin L Lee, DDS<sup>3,4</sup>**

<sup>1</sup>Private Practice in Oral, Maxillofacial and Reconstructive Surgery, Aiea, USA

<sup>2</sup>Clinical Professor of Surgery, Department of Periodontology and Oral Implantology, Kornberg School of Dentistry, Temple University, Philadelphia, USA

<sup>3</sup>Second Year Oral and Maxillofacial Surgery Resident, Department of Oral and Maxillofacial Surgery, Highland Hospital, Oakland, USA

<sup>4</sup>University of the Pacific, Arthur A Dugoni School of Dentistry, San Francisco, USA

**\*Corresponding author:** Cameron YS Lee, DMD, MD, PHD, MPH, Private Practice in Oral, Maxillofacial and Reconstructive Surgery, Aiea, Hawaii 96701 USA; Clinical Professor of Surgery, Department of Periodontology and Oral Implantology, Kornberg School of Dentistry, Temple University, Philadelphia, PA 19140 USA



## Abstract

The Stafne bone cavity (SBC) is classically described as an asymptomatic unilateral depression or concavity localized on the medial surface of the posterior mandible between the inferior alveolar canal and inferior border. The authors present a rare case report of the Stafne bone cavity (SBC) in the bilateral ramus of the mandible that has not been previously reported in the English medical and dental literature. The bilateral anatomic location proved to be a diagnostic challenge using plain film radiography. Imaging studies such as cone beam CT scans can assist the clinician in the definitive diagnosis without surgical intervention.

## Keywords

Stafne bone cavity (SBC), Rare, Bilateral, Ramus, Anatomic variant, Cone beam CT scan

## Introduction

Stafne bone cavity (SBC) is classically described as an asymptomatic unilateral depression or concavity localized on the medial surface of the posterior mandible between the inferior alveolar canal and inferior border [1]. It is considered a pseudocyst as the lesion does not have an epithelial lining. It is hypothesized that during embryological development of the mandible from Meckel's cartilage, the submandibular gland tissue is entrapped that leads to an osseous concavity on the medial surface of the mandible [1,2]. The authors present a case report

of the Stafne bone cavity (SBC) in the bilateral ramus of the mandible observed on panoramic radiography and cone beam computed tomography (CBCT) that has not been previously reported in the English medical and dental literature.

Radiographic features (Figure 1) of the SBC are a well-circumscribed unilocular, round or elliptical shaped radiolucency in the posterior mandible that are approximately 10 to 30 mm in length [1,3,4]. The radiographic lesion is often incidentally discovered when the patient

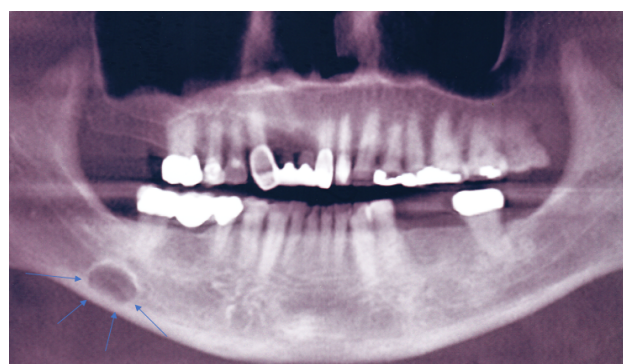

**Figure 1:** Panoramic radiograph of classically described SBC of the right posterior mandible illustrates the well-defined unilocular radiolucency in the right posterior mandible between the inferior alveolar canal and the inferior border of the mandible (Blue arrows).

completes a routine panoramic radiograph at the dentist office and does create concern for the dentist as it can mimic a cystic lesion [3,5,6].

The SBC can be difficult to diagnose when the lesion is localized to a different anatomic area of the mandible. Philipsen, et al. described four variants of the SBC based on anatomic location of the mandible. The most common location is the medial surface of the posterior mandible from the first molar to the angle [1,3,4]. An atypical location of the SBC other than the posterior mandible on a panoramic radiograph may present a diagnostic challenge regarding osseous pathology. The incidence of the SBC has been reported to range from 0.1 to 6.06% [7].

This case report describes the presence of the SBC of the bilateral ramus of the mandible during completion of a panoramic radiograph and CBCT in preparation for dental implant surgery [8].

## Case Report

A 40-year-old asymptomatic Caucasian female presented to the office upon referral from her dentist for dental implant consultation. The treatment plan is to replace endodontically fractured and infected tooth #30. The patient's medical history was unremarkable.

Maxillofacial examination was unremarkable. No facial swelling, masses or asymmetry was observed. The TMJ examination was normal. No pain or tenderness to

digital palpation was observed in the bilateral preauricular region. Other than tooth #30, the oral examination was negative for soft or hard tissue pathology. The formal dental implant workup included imaging studies consisting of a panoramic radiograph and cone beam CT scan (120 kVp, 5 mA, 7.4 sec). The panoramic radiograph revealed two, well-circumscribed radiolucent areas in the right ramus of the mandible and a unilocular radiolucent lesion in the left ramus of the mandible (Figure 2). Further evaluation utilizing cone beam CT scan imaging (i-CAT FLX, Imaging Sciences, Hatfield, PA) revealed three well-defined unilocular, elliptical shaped radiolucent lesions in the bilateral ramus of the mandible at the level of the sigmoid notch (Figure 3, Figure 4A and Figure 4B). Based on imaging studies, the diagnosis was consistent with Stafne bone cavity of the bilateral ramus of the mandible and not a pathological condition. The patient was informed of the diagnosis and no treatment indicated for this rare anatomic variant of the SBC.

## Discussion

There is a paucity of published case reports of SBC

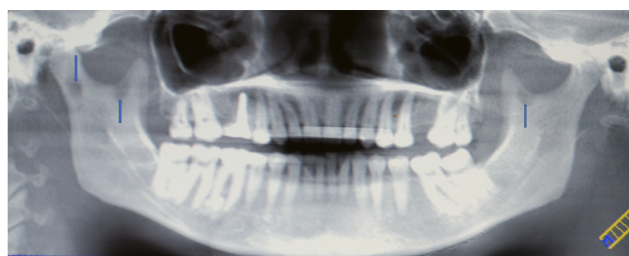

**Figure 2:** Panoramic radiograph reveals radiolucent lesions in the bilateral ramus of the mandible (Blue arrows).

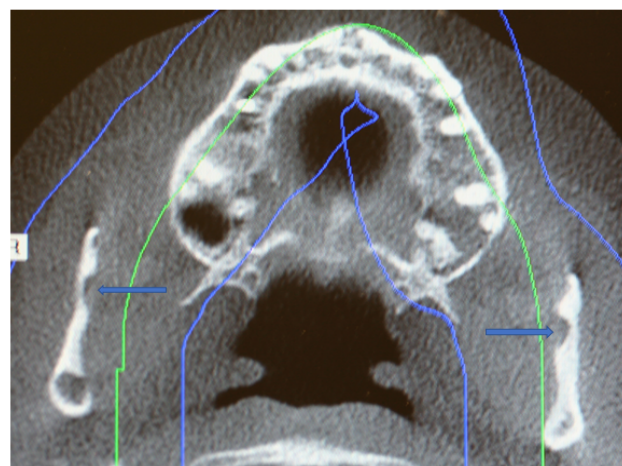

**Figure 3:** Axial cone beam CT scan showing SBC (Blue arrows) with herniation of soft tissue of the bilateral ramus of the mandible.

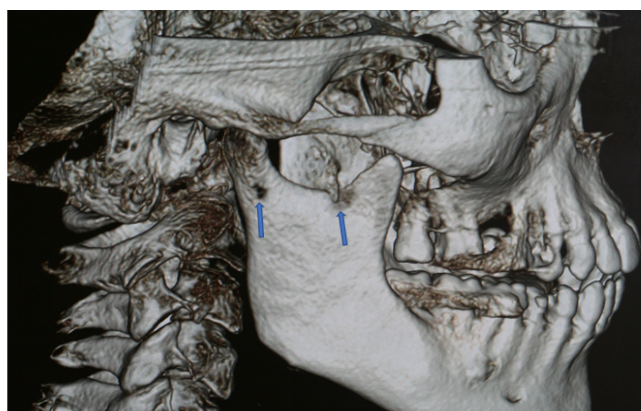

A

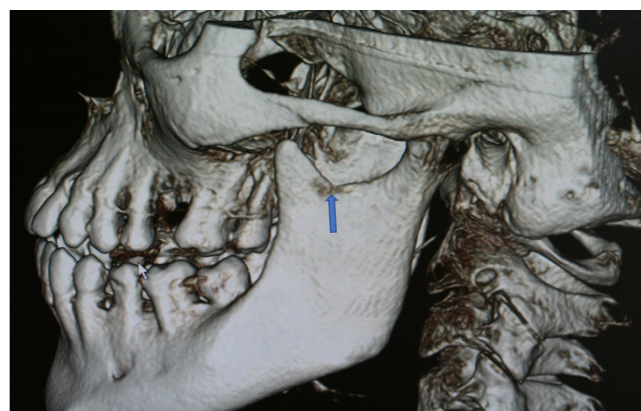

B

**Figure 4:** (A) 3D cone beam CT reconstruction images showing two SBC in right ramus (Blue arrows); (B) 3D cone beam CT reconstruction images showing SBC in left ramus (Blue arrow).



in the subcondylar or ascending ramus of the mandible in the English world medical and dental literature [9-19]. Ertas, et al. [14] described two SBC localized to the right ramus in their case report. An atypical variant in the subcondylar region of the mandible near the parotid gland was first reported by Wolf [9] and later Barker [10]. Both authors described the variant as a “parotid or ramus” variant of the Stafne bone cavity. In 2004, Campos, et al. [11] using cone beam CT scan technology reported a parotid gland variant of the SBC as a salivary gland defect. Using computed tomography Sisman, et al. [3] showed that the SBC is due to the presence of aberrant submandibular gland tissue entrapped within the osseous defect on the medial surface of the mandible. Based on these findings, the authors of this report hypothesize that in our patient parenchymal tissue of the bilateral parotid gland became entrapped in the developing ramus of the mandible that could lead to a similar osseous concavity (Figure 3) [20]. Based on the number of cases reported, SBC localized to the unilateral ramus is considered a rare variant. To the best of our knowledge, there are less than twelve case reports of SBC localized to this area of the mandible. In our reported case, bilateral ramus involvement is even rarer.

Intraosseous radiolucency's in the ramus are rarely observed and diagnosis can be challenging and lead to unnecessary surgery. The differential diagnosis of SBC may include the following: odontogenic cyst, aneurysmal bone cyst, traumatic bone cyst, osteoporotic bone marrow defect, ameloblastoma, myxoma, hemangioma, multiple myeloma, giant cell tumor and metastatic disease [5,21,22]. However, deposition of fat, vascular, and salivary glandular tissue herniated into the osseous concavity should also be considered in the differential diagnosis. Based on the anatomic location and imaging results in our asymptomatic patient, the diagnosis was consistent with a rare variant of the SBC localized to the bilateral ramus of the mandible. No treatment is indicated for this anatomic variant of the SBC. However, when the diagnosis is uncertain, magnetic resonance imaging and biopsy should be considered [3,20,21].

## Conclusion

Unilateral Stafne bone cavity (SBC) of the mandibular ramus is a rare clinical entity. Bilateral ramus involvement is even rarer and proved to be a diagnostic challenge in our patient. Knowledge of clinical anatomy and adjunctive 3D imaging studies such as cone beam CT scan helped confirm the diagnosis of SBC in the bilateral ramus of the mandible in our patient.

## Authors Disclosure

None declared.

## References

1. Stafne EC (1942) Bone cavities situated near the angle of the mandible. *JADA* 29: 1969-1972.
2. Carlson G (2000) The salivary glands. Embryology, anatomy, and surgical applications. *Surg Clin North Am* 80: 261-273.
3. Sisman Y, Miloglu O, Sekerci AE, Yilmaz AB, Demirtas O, et al. (2012) Radiographic evaluation on prevalence of Stafne bone defect: A study for two centres in Turkey. *Dentomaxillofac Radiology* 41: 152-158.
4. Arij E, Fujiwara N, Tabata O, Nakayama E, Kanda S, et al. (1993) Stafne's bone cavity. Classification based on outline and content determined by computed tomography. *Oral Surg Oral Med Oral Pathol Oral Radiol Endod* 76: 375-380.
5. Philipsen HP, Takata T, Reichart PA, Sato S, Suei Y (2002) Lingual and buccal mandibular bone depressions: a review based on 583 cases from a world-wide literature survey, including 69 new cases from Japan. *Dentomaxillofac Radiol* 31: 281-290.
6. Tsui SH, Chan FF (1994) Lingual mandibular bone defect. Case report and review of the literature. *Aust Dent J* 39: 368-371.
7. Yildirim D, Gormez O, Bozdemir E, Ulkem A, Omer Y, et al. (2017) Imaging characteristics of Stafne's Bone Cavity: Pictorial Essay. *Iran J Radiol* 14: e40701.
8. Quesada-Gomez C, Valmaseda-Castellon E, Berini-Ayres L, Cosme Gay-E (2006) Stafne bone cavity: A retrospective study of 11 cases. *Med Oral Pathol Oral Cir Bucal* 11: E277-E280.
9. Wolf J (1985) Bone defects in mandibular ramus resembling developmental bone cavity (Stafne). *Proc Finn Dent Soc* 81: 215-221.
10. Barker GR (1988) A radiolucency of the ascending ramus of the mandible associated with invested parotid salivary gland material and analogous with a Stafne bone cavity. *Br J Oral Maxillofac Surg* 26: 81-84.
11. Campos PS, Panella J, Crusoe-Rebello IM, Azevedo RA, Pena N, et al. (2004) Mandibular ramus-related Stafne bone cavity. *Dentomaxillofac Radiol* 33: 63-66.
12. Shields ED (2000) Technical note: Stafne static mandibular bone defect- further expression on the buccal aspect of the ramus. *Am J Phys Anthropol* 111: 425-427.
13. Kahn JL, Bourjat P, Barriere P (2002) Ectopic parotid gland in the mandible and masseter muscle. *Rev Stomatol Chir Maxillofac* 103: 195-197.
14. Ertas ET, Atici MY, Kalabalik F, Ozlem Ince (2013) An unusual case of double idiopathic ramus-related Stafne bone cavity. *Oral Radiol* 29: 193-197.
15. Lee KH, Thiruchelvam JK, McDermott P (2015) An unusual presentation of Stafne bone cyst. *J Maxillofac Oral Surg* 14: 841-844.
16. Anbiaee N, Ebrahimi S, Ebrahimnejad H, Maryam Mohamadzade R, Zoha Sahebhasagh (2016) Stafne bone defect in the ramus of the mandible: A case report. *J Dentomaxillofac Radiol Pathol Surg* 5: 37-41.
17. Chen CA, Ahn Y, Odell S, Mel Mupparapu M, Graham DM (2016) Developmental salivary gland depression in the ascending mandibular ramus: a cone beam computed tomography study. *Imaging Sci Dent* 46: 223-237.
18. De Araujo Neto FB, Carneiro SGB, Fugita DYA, Lessa FHM, Gotardo JD, et al. (2017) Stafne's bone defect in atypical location: Between the subcondylar region of the neck of the mandible ramus. *Open Journal of Medical Imaging* 7: 124-129.

19. Hisatomi M, Munhoz L, Asaumi J, Arita ES (2017) Parotid mandibular bone defect: A case report emphasizing imaging features in plain radiographs and magnetic resonance imaging. *Imaging Sci Dent* 47: 269-273.
20. Branstetter BF, Weissman JL, Kaplan SB (1999) Imaging of a Stafne bone cavity: What MR adds and why a new name is needed. *AJNR AM J Neuroradiol* 20: 587-589.
21. Drage N, Renton T, Odell E (2003) Atypical stafne bone cavity. *Clin Radiol Extra* 58: 51-53.
22. Belmonte-Caro R, Velez-Gutierrez MJ, Garcia DeLa Vega-Sosa FJ, García-Perla-García A, Pedro A Infante-Cossío PA, et al. (2005) A Stafne's cavity with unusual location in the mandibular anterior area. *Med Oral Pathol Oral Cir Bucal* 10: 173-179.