Warchol and Dudek. Int Arch Urol Complic 2017, 3:028

DOI: 10.23937/2469-5742/1510028

Volume 3 | Issue 2 Open Access



CASE REPORT

# Serious Complication after Laser Treatment of Ureterocele in an Infant

#### Stanislaw Warchol\* and Teresa Dudek

Department of Pediatric Surgery and Urology, Medical University of Warsaw, Warsaw, Poland

\*Corresponding author: Stanislaw Warchol, PhD, MD, Department of Pediatric Surgery and Urology, Medical University of Warsaw, 02-091 Zwirki and Wigury Street, Warsaw, Poland, Tel: (48)-606-189-852; (48-22)-3179746, E-mail: swarchol@poczta.onet.pl

#### **Abstract**

Endoscopic decompression has been recently suggested as the first line treatment of ureterocele in children, including laser transurethral incision. We report a case of a unique but very serious complication after simple ureterocele puncture using a holmium laser in an infant. A 6-week-old male with a history of laser treatment of right simple ureterocele (procedure performed at the other institution 2 days earlier) was admitted because of sepsis. Imaging studies revealed urine leak around the bladder. Destroyed right bladder wall with perforation (locally coagulated and buried tissue) and damaged distal part of the right ureter along the distance of 3-4 cm were found during cystoscopy and laparotomy. Bladder was closed wall after removal of damaged tissues and then end right ureterocutaneostomy was done. The presented case shows that one has to be very careful using new techniques for endoscopic treatment, especially in very young patients and complications may overweight the advantages.

### **Keywords**

Ureterocele, Laser therapy, Endoscopic incision, Children

#### Introduction

General principles of ureterocele management in children have evolved in recent years. Endoscopic puncture/incision is currently suggested as the first line treatment for ureteroceles, especially those associated with single system and intravesical ureteroceles. The timing of endoscopic intervention toward earlier periods has been noted [1-8]. Recently transurethral laser incision of ureterocele has been proposed as a safe and efficacious option [9-11]. The aim of this report is to present a unique but very serious complication after ureterocele puncture using a holmium laser in an infant.

# **Case Report**

A 6-week-old male after laser incision of a simple right ureterocele performed at the other hospital two days before admission to our institution, was admitted because of general bad condition and signs and symptoms of sepsis. Endoscopic incision was done as an outpatient procedure and a boy was discharged home immediately after cystoscopy.

Ultrasound (US) showed mild distention of the right collecting system and upper part of the right ureter

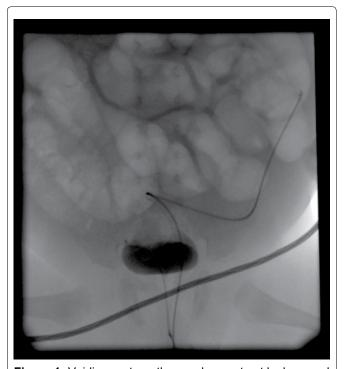

**Figure 1:** Voiding cystourethrography: contrast leak around the bladder on the right side.



**Citation:** Warchol S, Dudek T (2017) Serious Complication after Laser Treatment of Ureterocele in an Infant. Int Arch Urol Complic 3:028. doi.org/10.23937/2469-5742/1510028

Received: April 15, 2017: Accepted: June 22, 2017: Published: June 24, 2017

**Copyright:** © 2017 Warchol S, et al. This is an open-access article distributed under the terms of the Creative Commons Attribution License, which permits unrestricted use, distribution, and reproduction in any medium, provided the original author and source are credited.

DOI: 10.23937/2469-5742/1510028 ISSN: 2469-5742

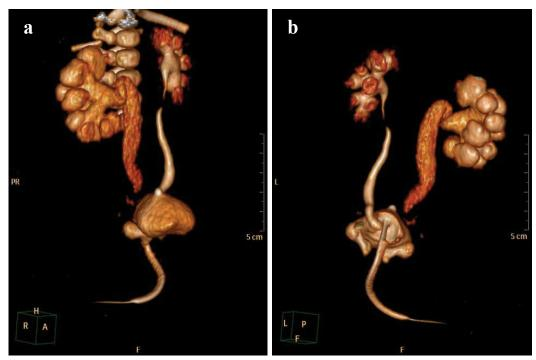

Figure 2: a) Computed tomographic urography; b) Dilatation of the right collecting system, no visible distal part of the right ureter, contrast leak at the end of the right ureter.

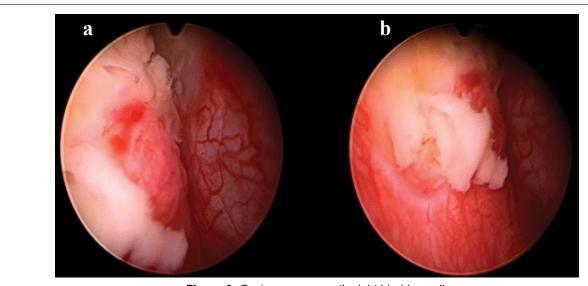

Figure 3: Cystoscopy: necrotic right bladder wall.

and fluid collection around the bladder. The results of Voiding Cystourethrography (VCUG) suggested contrast leak localized paravesically (Figure 1). Computed Tomographic Urography (CTU) showed dilatation of the right collecting system, only partially visible right ureter and contrast leak from its distal end above the bladder (Figure 2a and Figure 2b).

Cystoscopy revealed necrotic right bladder wall (Figure 3a and Figure 3b). During laparotomy completely destroyed bladder wall on the right side with perforation (locally coagulated and buried tissues) together with damage of the distal 3-4 cm of the right ureter was found. Healthy appearing ureter was present 4-5 cm above the bladder. Also, anterior wall of the rectum was involved, but without perforation (Figure 4a, Figure 4b and Figure 4c). After removal of damaged tissues the

bladder was closed in layers and finally end right ureterocutaneostomy was done.

Immediate postoperative period was uneventful. Control CTU showed no urinary tract leak. Radionuclide examination showed right renal parenchyma scarring with slightly diminished function (45% ERPF). Recurrent Urinary Tract Infections (UTI) were observed during first two months together with progressing stenosis of cutaneous orifice of end ureterocutaneostomy (Figure 5). This stenosis required reoperation with further excision of distal part of scarred ureter and more proximal localization of stomy (Figure 6).

Good function of the ureterostomy, no dilatation of the right collecting system and no UTIs were noted during almost 4 years observation.

DOI: 10.23937/2469-5742/1510028 ISSN: 2469-5742

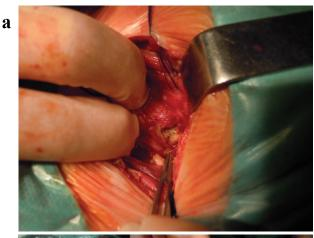

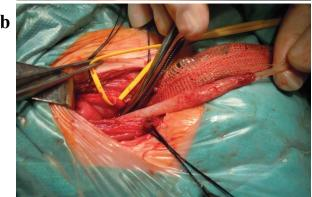

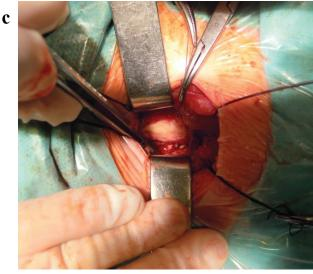

**Figure 4:** a) Intraoperative view: destroyed bladder wall on the right side with perforation; b) Intraoperative view: damaged distal part of the right ureter, healthy appearing ureter 4-5 cm above the bladder; c) Intraoperative view: buried anterior wall of the rectum.

## **Discussion**

Several techniques for endoscopic ureterocele decompression in children have been previously used, including incision with electrocautery, cold knife incision, puncture with a stylet [3,4,8,10]. Regardless the technique used, the only encountered and described complication, was new-onset Vesicoureteral Reflux (VUR) into the punctured system. Reported rates of postoperative VUR ranged from 18 to 27% [1-4,6,8].

The use of holmium: YAG laser to incise ureterocele

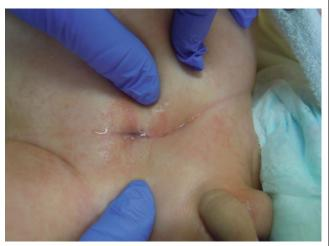

**Figure 5:** Stenosis of cutaneous orifice of the end uretero-cutaneostomy.

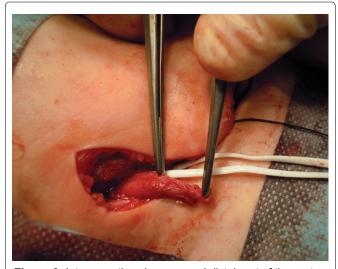

Figure 6: Intraoperative view: scarred distal part of the ureter.

has been proposed in older children and also in neonates [9,11]. Also, fetoscopic laser surgery to decompress ureterocele prenatally is reported [12-15]. Up to date the largest series of laser treatment of ureterocele using holmium: YAG laser in neonates, including 8 cases, was published in 2015. No intraoperative complications were observed [11].

All authors who presented the results of laser ureterocele treatment in children underline the advantages of laser procedures. They conclude that holmium: YAG laser puncture or incision is a safe, efficacious option and even should be considered as the initial treatment in most patients. The main described advantage is that the use of laser allows for more precise, controlled and accurate incision of ureterocele with the very short penetration of the holmium laser. Also, additional, but theoretical benefit is that laser fibres do not have the local thermal effect, as compared with standard electrocautery.

To our knowledge our report is perhaps the first to present the serious side effect of laser therapy. According to our observation it can be clearly stressed that one have to be very careful using new techniques for endoscopic treatment and have to take into consideration that possible complications may overweight the advantages.

#### References

- Hagg MJ, Mourachov PV, Snyder HM, Canning DA, Kennedy WA, et al. (2000) The modern endoscopic approach to ureterocele. J Urol 163: 940-943.
- Cooper CS, Passerini-Glazel G, Hutcheson JC, Iafrate M, Camuffo C, et al. (2000) Long-term follow-up of endoscopic incision of ureteroceles: intravesical versus extravesical. J Urol 164: 1097-1099.
- Chertin B, Fridmans A, Hadas-Halpern I, Farkas A (2001) Endoscopic puncture of ureterocele as a minimally invasive and effective long-term procedure. Eur Urol 39: 332-336.
- Chertin B, de Caluwé D, Puri P (2003) Is primary endoscopic puncture of ureterocele a long-term effective procedure?
  J Pediatr Surg 38: 116-119.
- Di Renzo D, Ellsworth PI, Caldamone AA, Chiesa PL (2010) Transurethral puncture for ureterocele-which factors dictate outcomes? J Urol 184: 1620-1624.
- Pohl HG (2011) Recent advances in the management of ureteroceles in infants and children: why less may be more. Curr Opin Urol 21: 322-327.
- 7. Boucher A, Cloutier J, Rousseau A, Charrois R, Bolduc S

- (2013) Is an initial endoscopic treatment for all ureteroceles appropriate? J Pediatr Urol 9: 339-343.
- Gander R, Asensio M, Royo GF, Lloret J (2016) Evaluation of the Initial Treatment of Ureteroceles. Urology 89: 113-117.
- 9. Marr L, Skoog SJ (2002) Laser incision of ureterocele in the pediatric patient. J Urol 167: 280-282.
- Janowski JT, Palmer JS (2006) Holmium: Yttrium-Aluminium-Garnet laser puncture of ureteroceles in neonatal period. Urology 68: 179-181.
- Pagano MJ, van Batavia JP, Casale P (2015) Laser ablation in the management of obstructive uropathy in neonates. J Endourol 29: 611-614.
- 12. Quintero RA, Homsy Y, Bornik PW, Allen M, Johnson PK (2001) In-utero treatment of fetal bladder-outlet obstruction by a ureterocele. Lancet 357: 1947-1948.
- Soothill PW, Bartha JL, Tizard J (2003) Ultrasound-guided laser treatment for fetal bladder outlet obstruction resulting from ureterocele. Am J Obstet Gynecol 188: 1107-1108.
- Godinho AB, Nunec C, Janeiro M, Carvalho R, Melo MA, et al. (2013) Ureterocele: antenatal diagnosis and management. Fetal Diagn Ther 34: 188-191.
- Montebruno XT, Martinez JM, Eixarch E, Gomez O, Garcia Aparicio L, et al. (2015) Fetoscopic laser surgery to decompress distal urethral obstruction caused by prolapsed ureterocele. Ultrasound Obstet Gynecol 46: 623-626.

